# **P-SU-22**

CLINICAL INNOVATIONS

## "Osseodensification Crestal Sinus Floor Elevation with or without Synthetic and Resorbable Calcium Phosphosilicate Putty"

Rodrigo Neiva, D.D.S, M.S., Bruna Tanello, D.D.S.\*, Wagner Duarte, D.D.S., PhD\*, Fred Silva D.D.S.\*, Srinivas Katta, D.D.S.\*, Salah Huwais, D.D.S. \*University of Florida College of Dentistry - Department of Periodontology

#### Background

Adequate bone volume surrounding dental implants at the time of implant placement has been suggested as a contributing factor for stable peri-implant bone levels. Bone height and density are often limited in the posterior maxilla. Sinus floor elevation is indicated to overcome these anatomical challenges.

#### **Background and Aim**

The aim of this study was to clinically and radiographically evaluate Osseodensification Crestal Sinus Floor elevation, with and without synthetic and resorbable calcium phosphosilicate putty (Novabone).

#### **Methods and Materials**

Forty-two implants (Astratech EV) were place in 28 patients using either Osseodensification alone (group 1, n=21) or Osseodensification combined with synthetic and resorbable calcium phosphosilicate putty (group 2, n=21). Insertion torque and RFA values were recorded. All implants were allowed to heal submerged, and restored at 4 months. Patients were re-evaluated at 6 and 12 months.

### Results

No adverse events or complications were observed throughout the study. All implants were successfully restored at 4 months, and remain in function since then. No statistically significant differences were observed in mean insertion torque values (group 1: 36.4 Ncm; group 2: 39.1 Ncm) or RFA values (group 1: 74.4; group 2 78.2) Group 2 demonstrated statistically significant superior gains of alveolar ridge height (group 2: 5.9 mm) when compared to group 1 (2.8 mm). All patients were satisfied with both treatment options and reported minimal post-op discomfort.

#### Conclusions

Osseodensification Crestal Sinus Floor elevation is a predictable and safe method for simultaneous placement of dental implants in the posterior maxilla. Osseodensification promotes adequate insertion torque values in areas of reduced bone height and density for predictable osseointegration of dental implants. Synthetic and Resorbable Calcium Phosphosilicate Putty use in combination with Osseodensification promotes additional vertical augmentation when compared to drilling with Osseodensification burs alone.

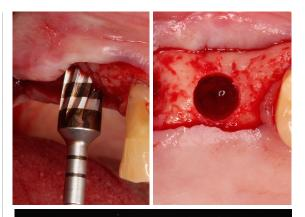

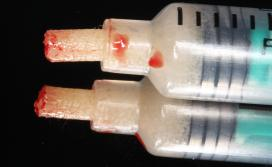

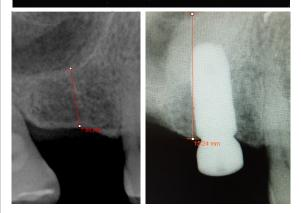

#### References

 Alifarag AM, Lopez CD, Neiva RF, Tovar N, Witek L, Coelho PG. Temporal osseointegration: Early biomechanical stability through osseodensification. J Orthop Res. 2018 Mar 14. doi: 10.1002/jor.23893

 Marin C, Bonfante E, Granato R, Neiva R, Gil LF, Marão HF, Suzuki M, Coelho PG. The Effect of Osteotomy Dimension on Implant Insertion Torque, Healing Mode, and Osseointegration Indicators: A Study in Dogs. Implant Dent. 2016 Dec;25(6):739-743.

3 - Oliveira PGFP, Bergamo ETP, Neiva R, Bonfante EA, Witek L, Tovar N, Coelho PG. Osseodensification outperforms conventional implant subtractive instrumentation: A study in sheep. Mater Sci Eng C Mater Biol Appl. 2018 Sep 1;90:300-307

4 - Lahens B, Neiva R, Tovar N, Alifarag AM, Jimbo R, Bonfante EA, Bowers MM, Cuppini M, Freitas H, Witek L, Coelho PG. Biomechanical and histologic basis of osseodensification drilling for endosteal implant placement in low density bone. An experimental study in sheep. J Mech Behav Biomed Mater. 2017 May;69:275-281

5 - Kim DM, Nevins M, Camelo M, Nevins ML, Schupbach P, Rodrigues VS, Fiorellini JP. Human histologic evaluation of the use of the dental putty for bone formation in the maxillary sinus: case series. J Oral Implantol. 2012 Aug;38(4): 391-8.

6 - Scarano A, Degidi M, lezzi G, Pecora G, Piattelli M, Orsini G, Caputi S, Perrotti V, Mangano C, Piattelli A. Maxillary sinus augmentation with different biomaterials: a comparative histologic and histomorphometric study in man. Implant Dent. 2006 Jun;15(2):197-207.

Presented at CONGRESS / 2011 CONGRESS / 2011 CONGRESS FROM OCTOBER 5<sup>th</sup> MADRID FROM OCTOBER 5<sup>th</sup>, 2017

EAOWI